

Endocrine Histology Slides

B.Puder, Ph.D.
Touro University

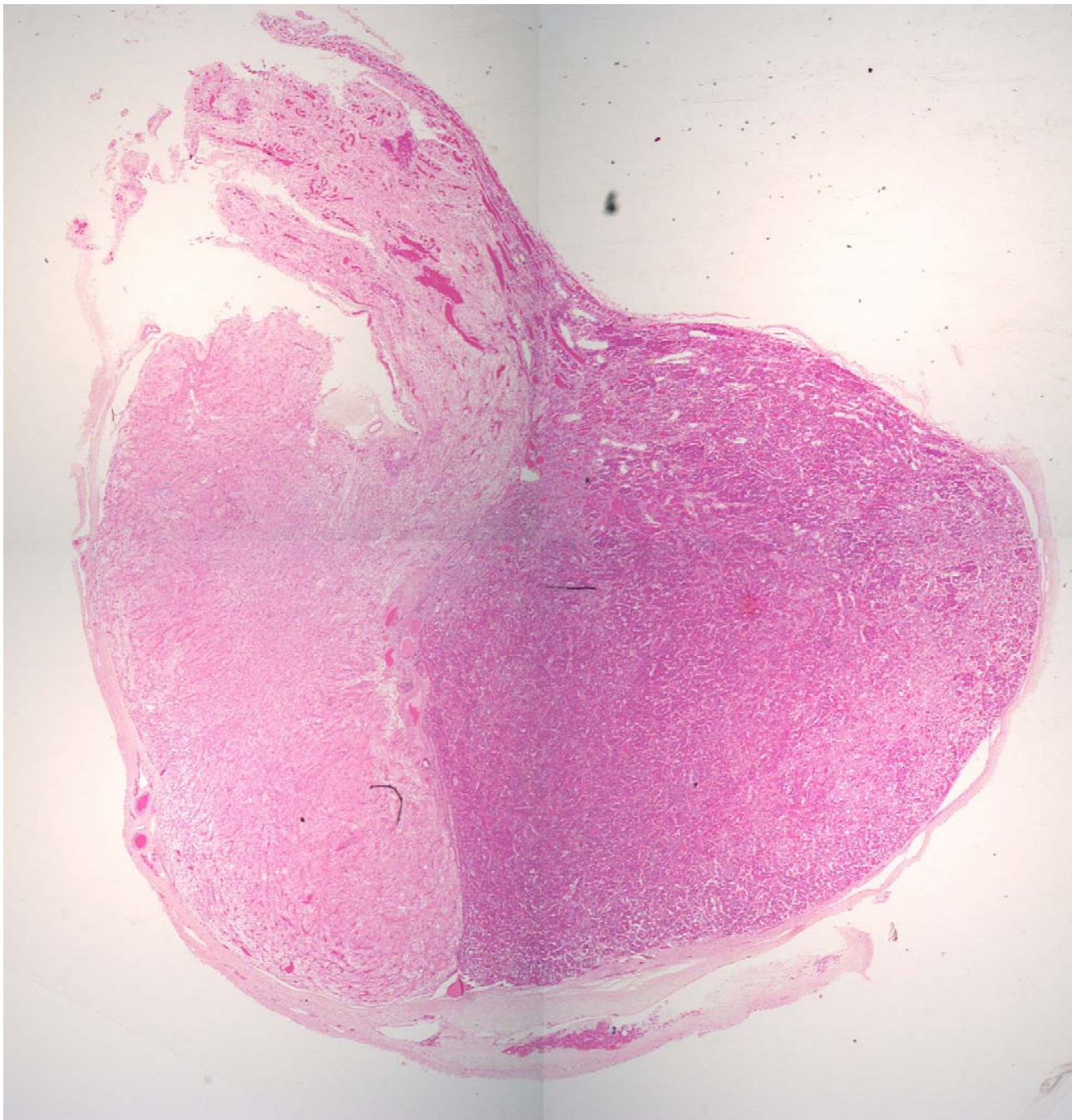

Image 1: 2X image pituitary

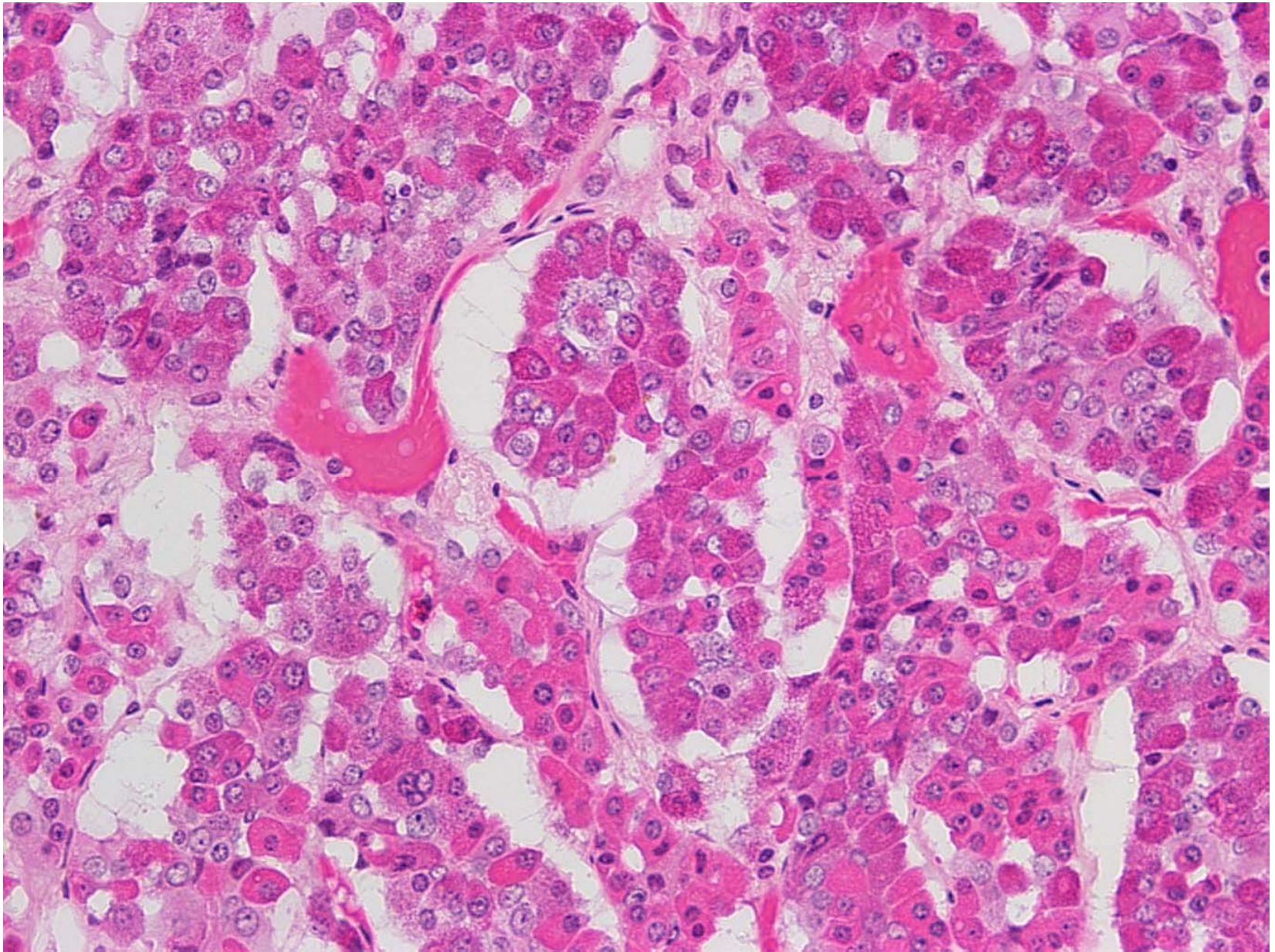

Image 2: 40X anterior lobe pituitary

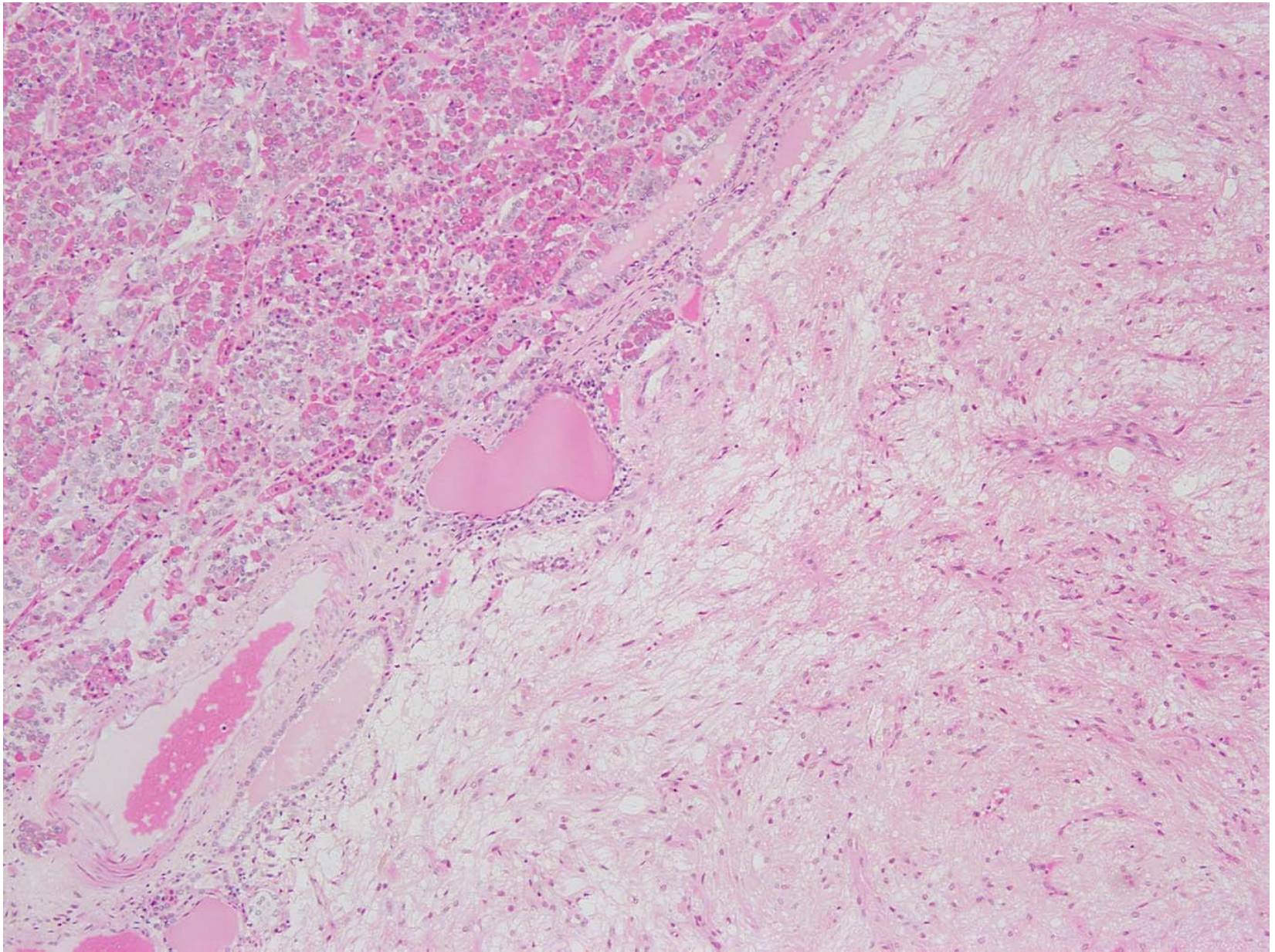

Image 3: 10X intermediate lobe pituitary

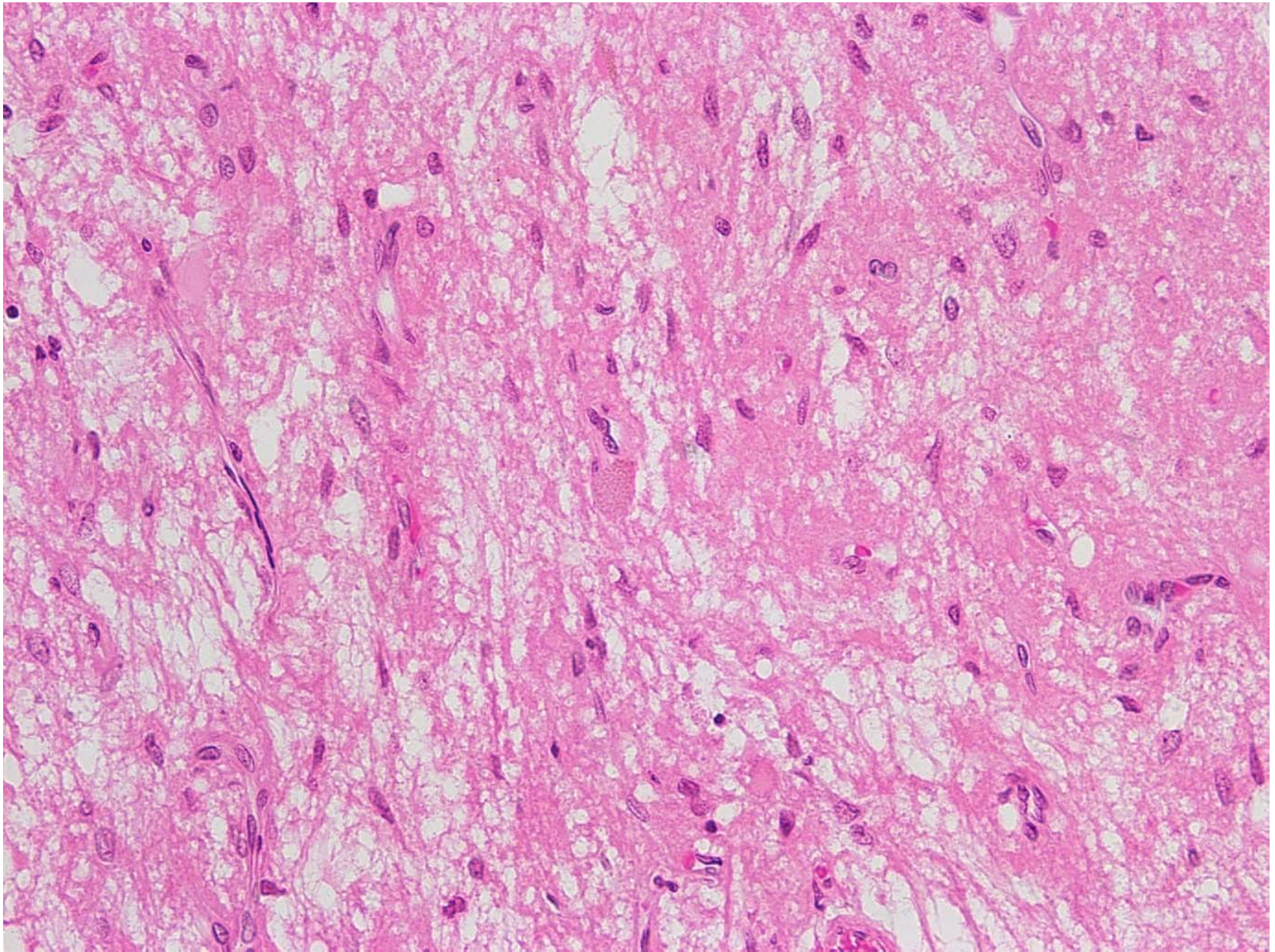

Image 4: 40X Herring body pituitary

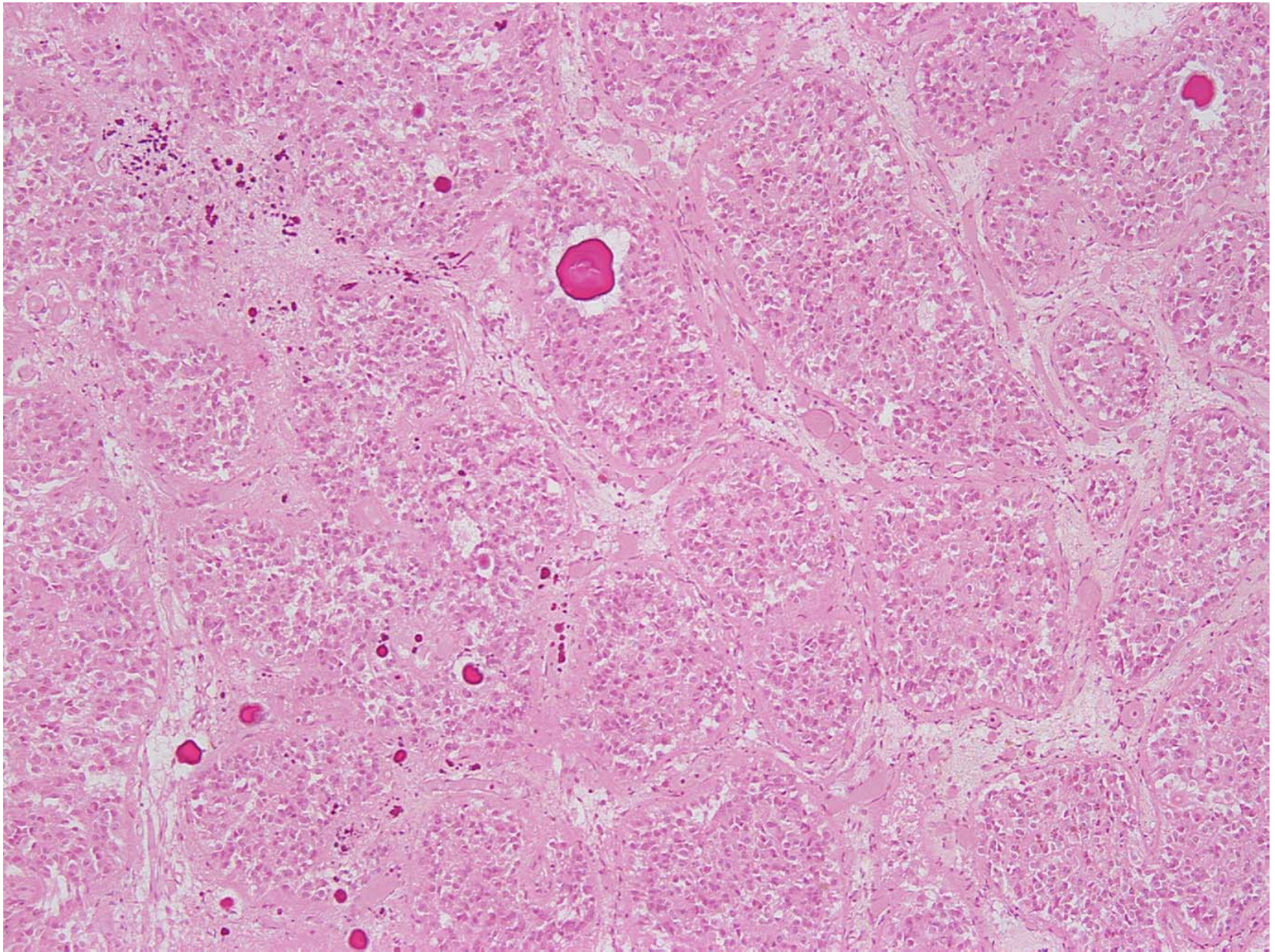

Image 5: 10X Pineal gland

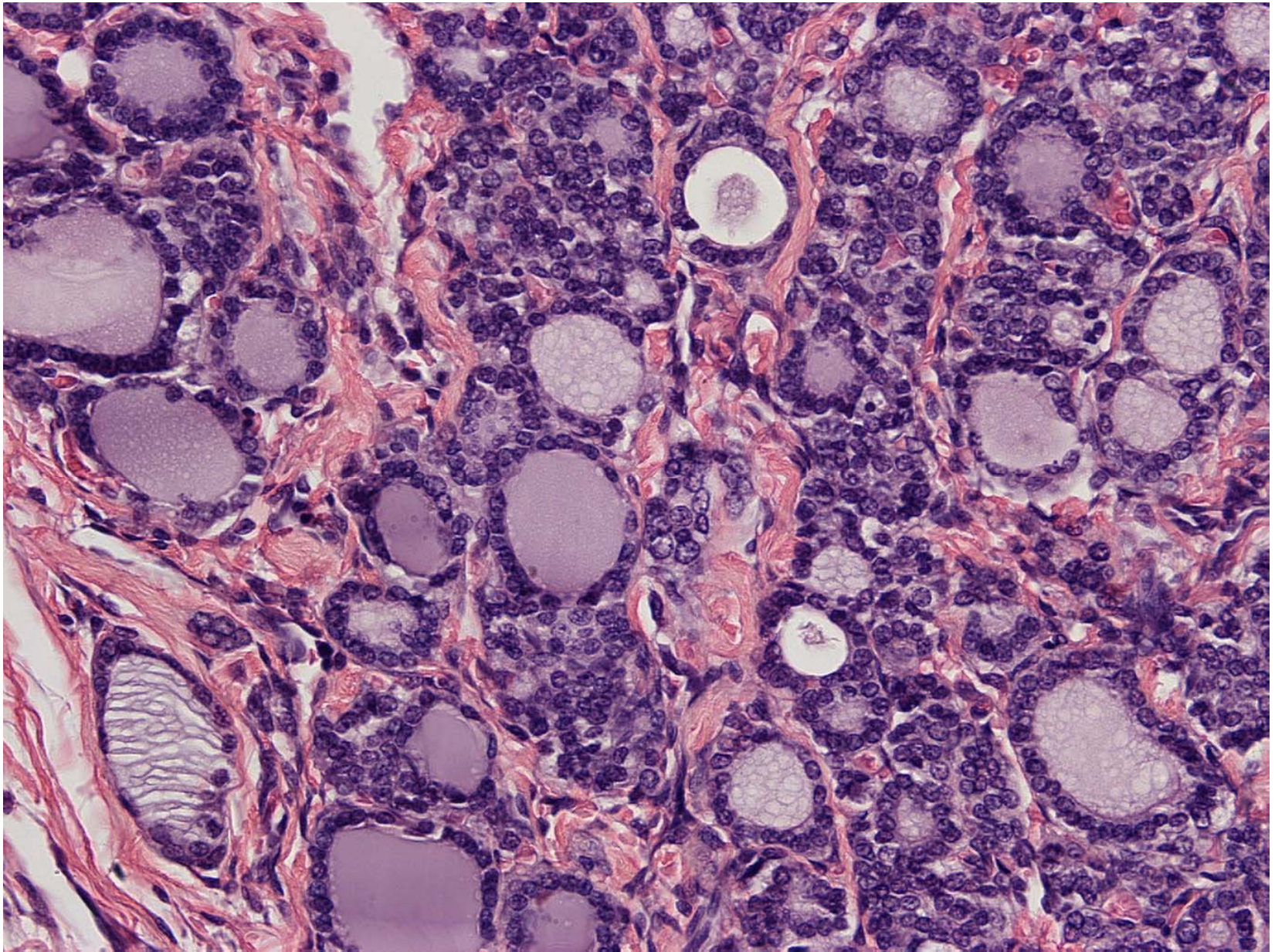

Image 6: 40X Thyroid gland

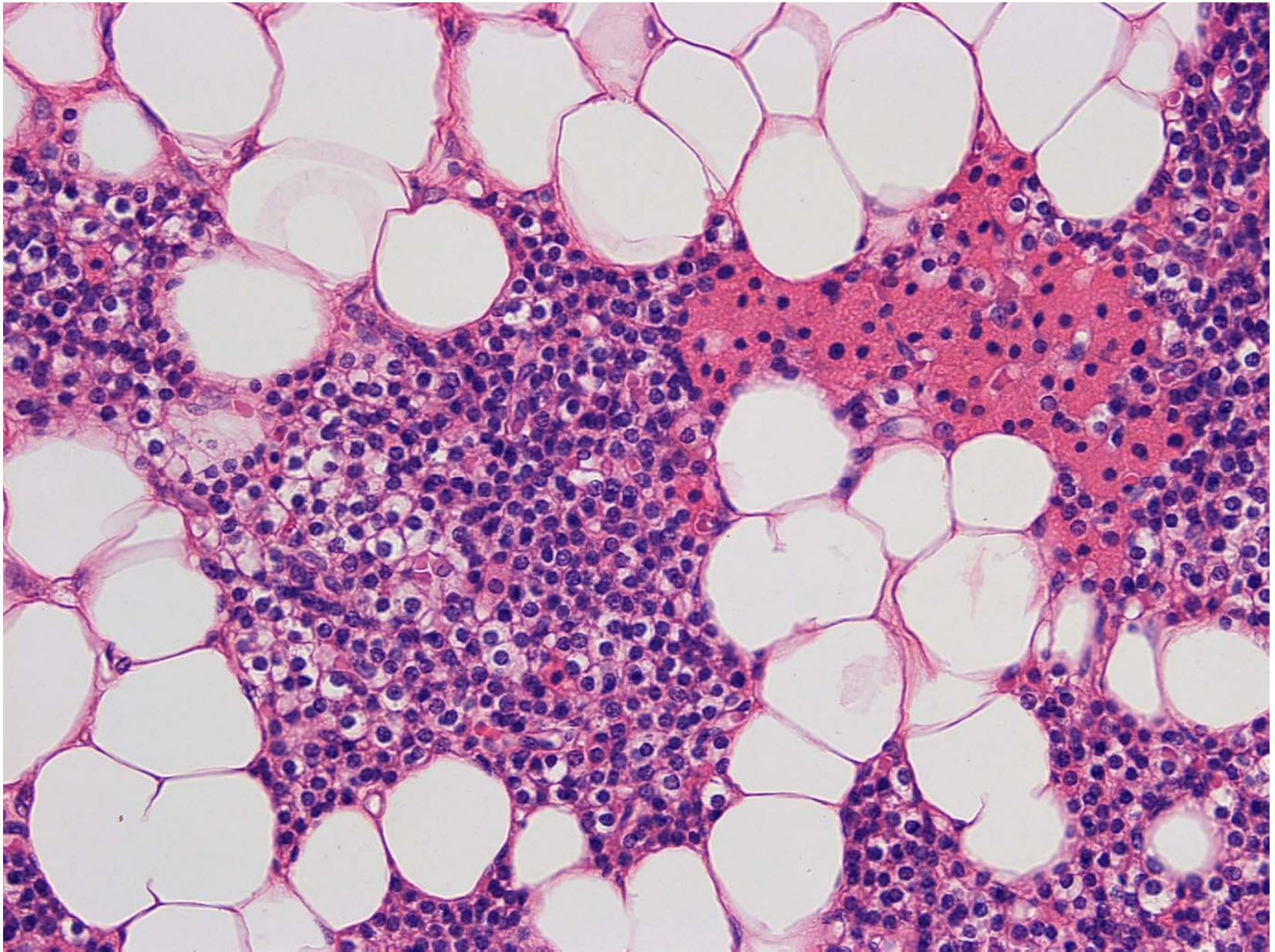

Image 7: 40X Parathyroid gland



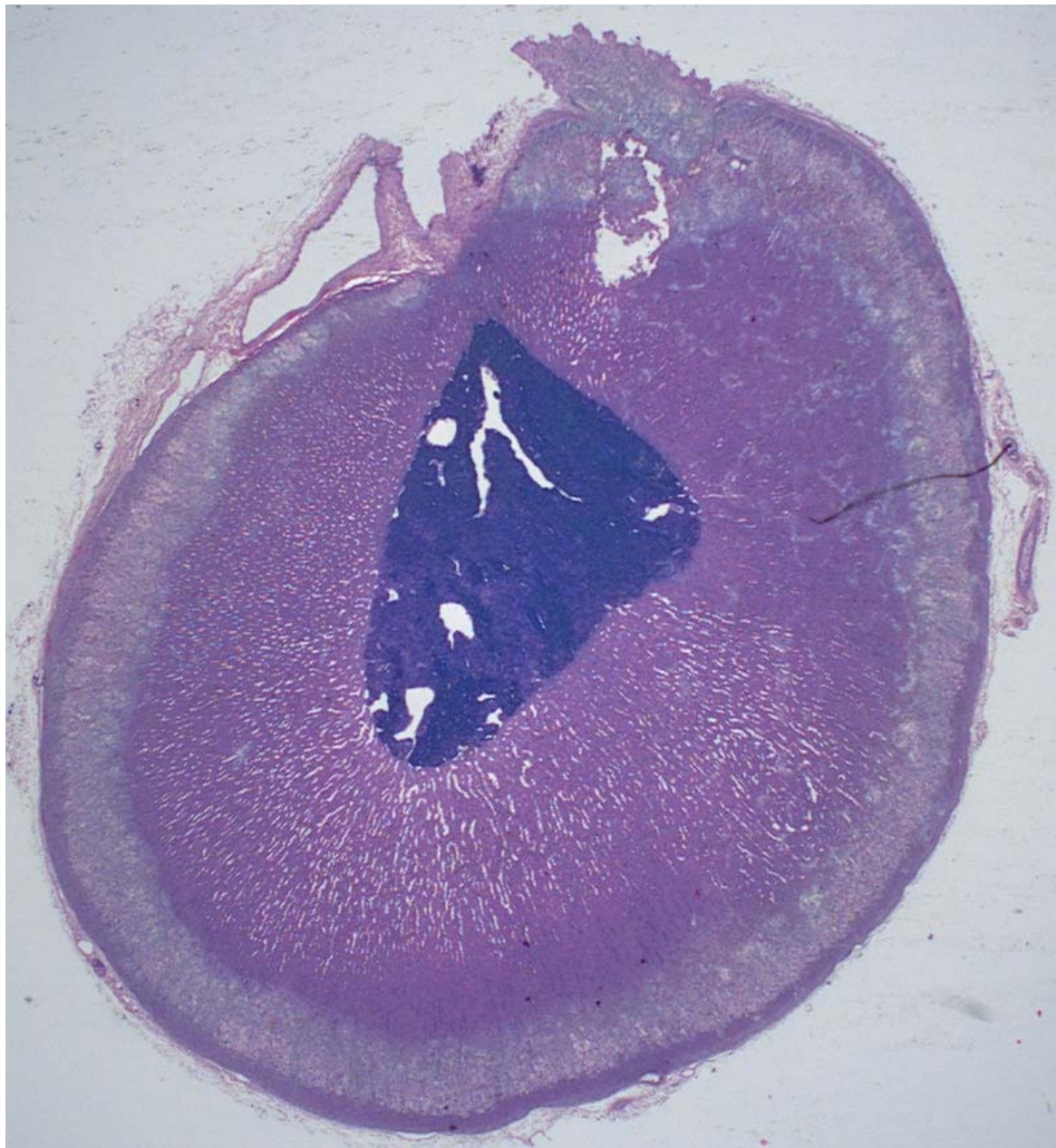

Image 8: 2X Adrenal gland



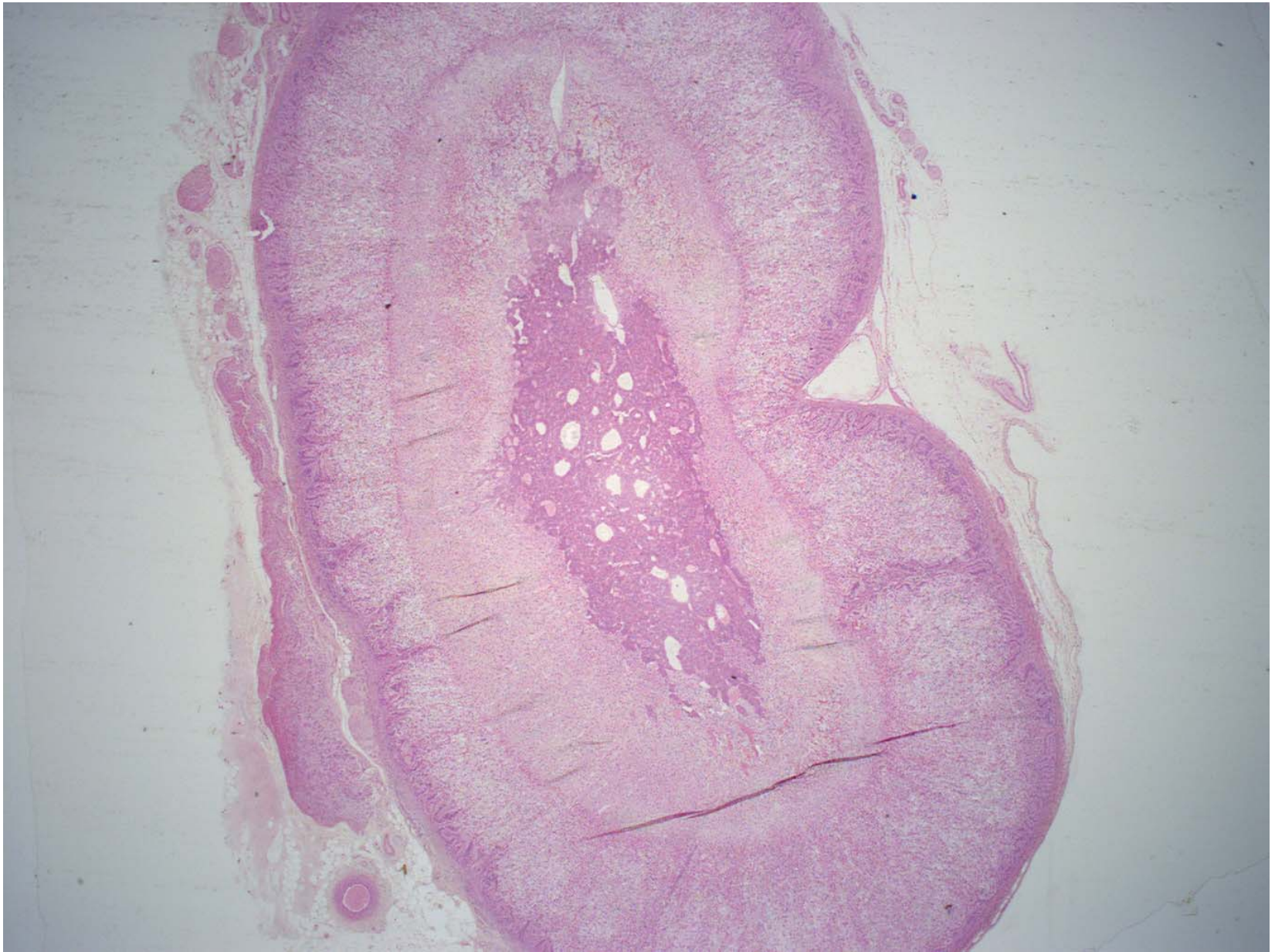

Image 9: 2X Adrenal gland

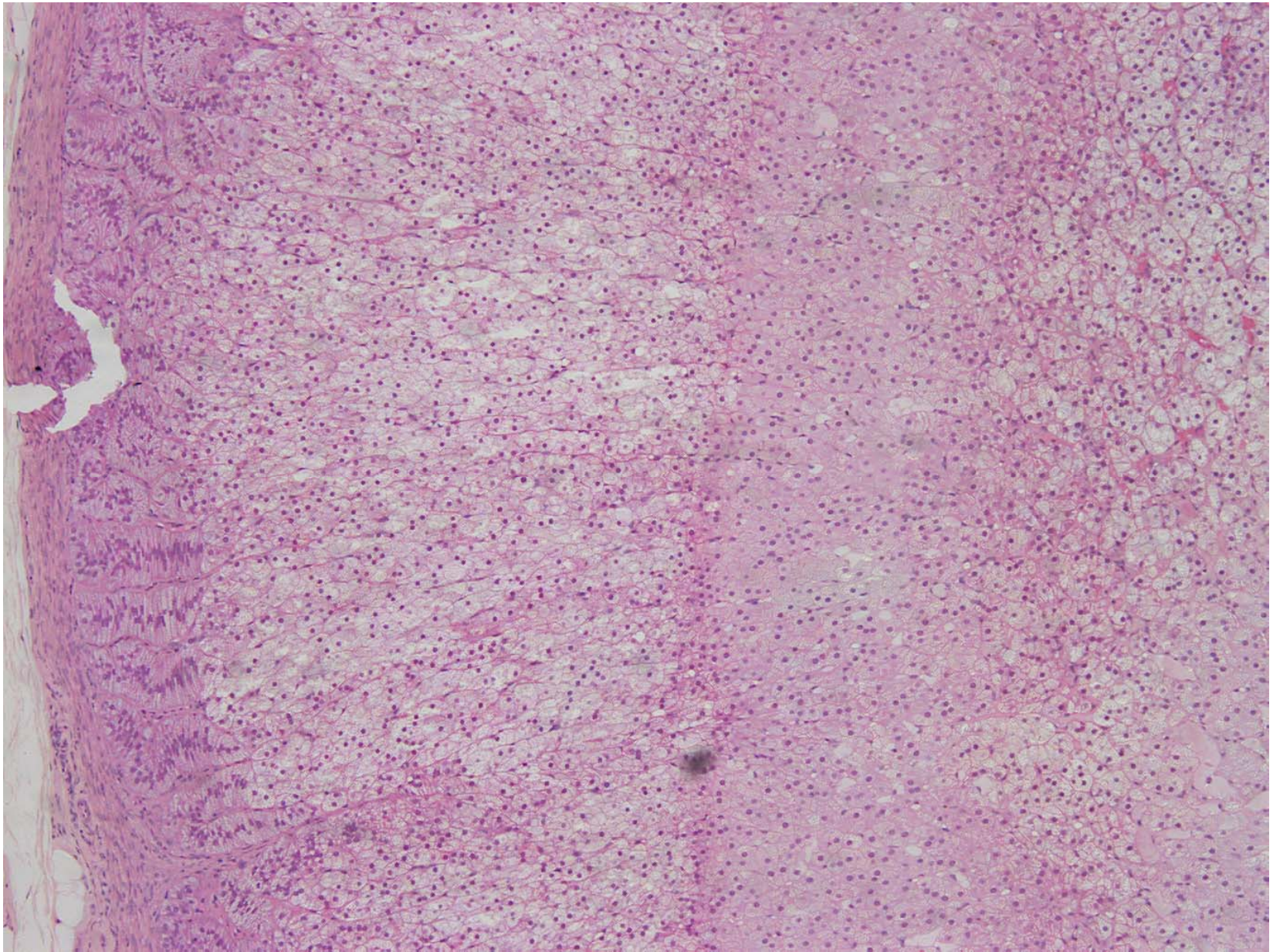

Image 10: 10X Adrenal cortex

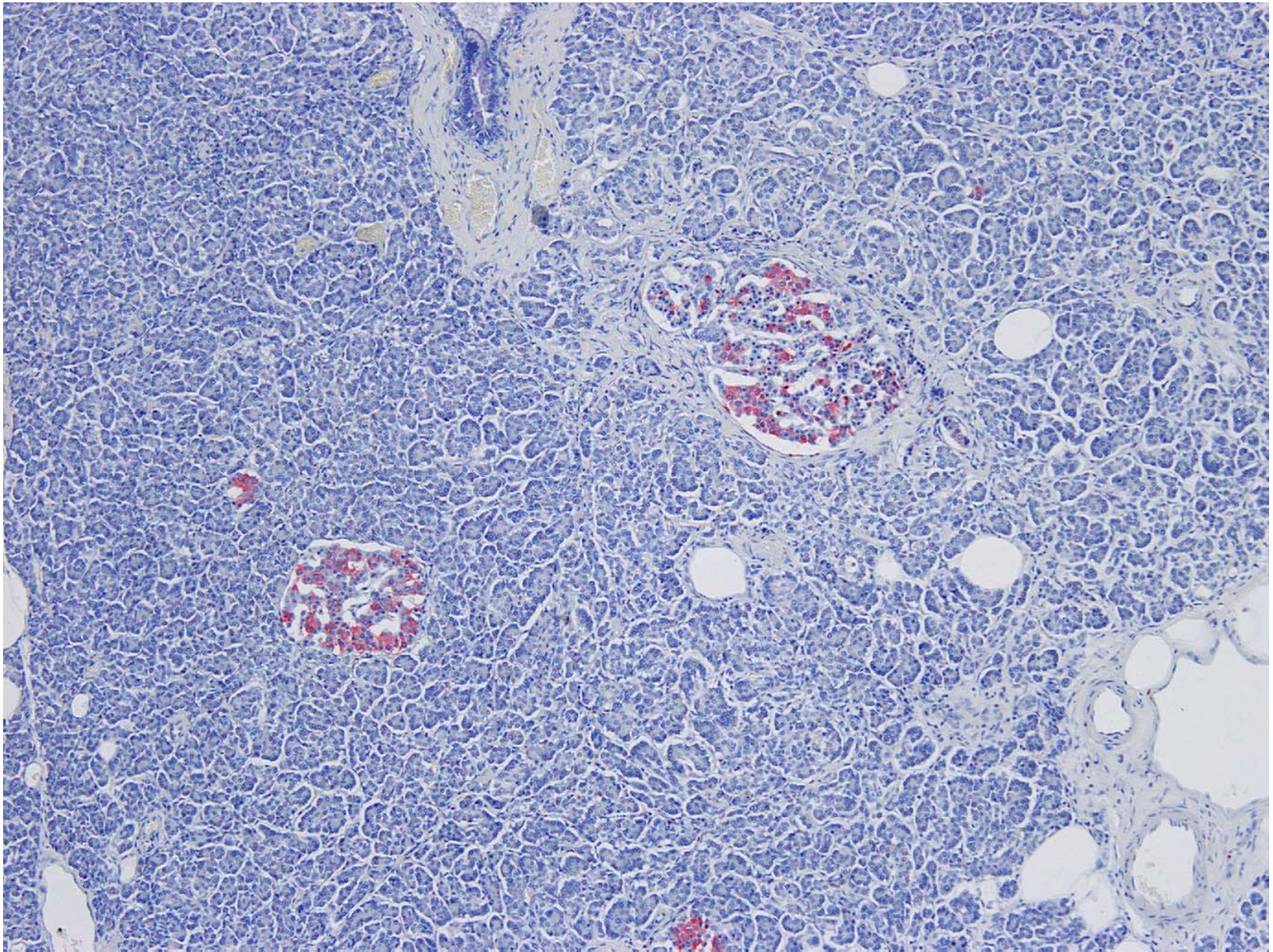

Image 11: 10X Pancreas immunostained for insulin

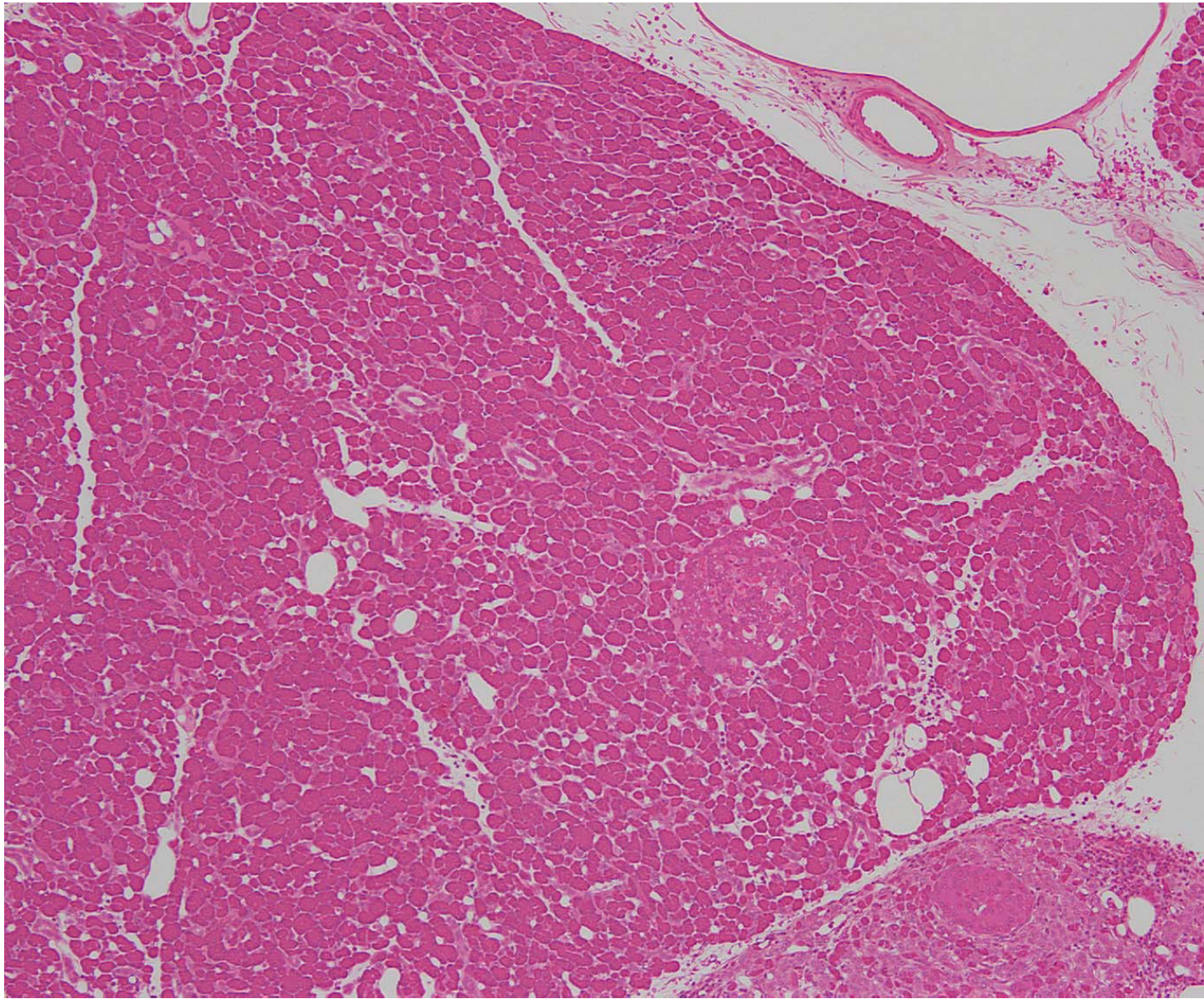

Image 12: 10X Pancreas (this image is slightly different than image 12 in the lab manual)

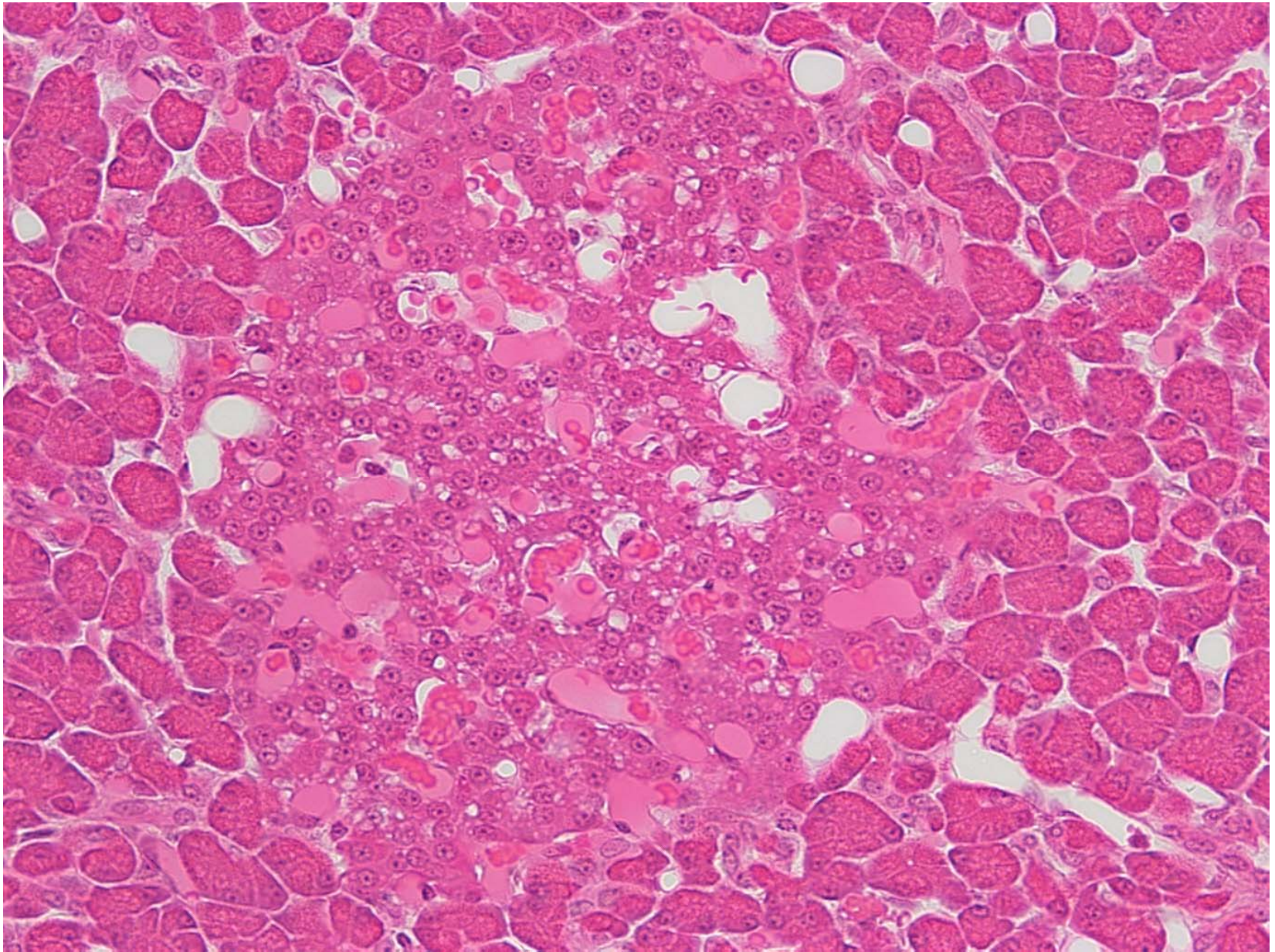

Image 13: 40X Endocrine Pancreas